

Journal Pre-proof

Assessing Viral Shedding and Infectivity of Tears in Coronavirus Disease 2019 (COVID-19) Patients

Ivan Seah Yu Jun, MBBS, Danielle E. Anderson, PhD, Adrian Eng Zheng Kang, BSc, Lin-Fa Wang, PhD, Pooja Rao, MBBS, Barnaby Edward Young, MB, BChir, David Chien Lye, MBBS, Rupesh Agrawal, MD

PII: S0161-6420(20)30311-0

DOI: <https://doi.org/10.1016/j.ophtha.2020.03.026>

Reference: OPHTHA 11179

To appear in: *Ophthalmology*

Received Date: 19 March 2020

Revised Date: 21 March 2020

Accepted Date: 21 March 2020



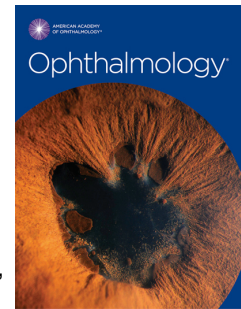

Please cite this article as: Yu Jun IS, Anderson DE, Zheng Kang AE, Wang L-F, Rao P, Young BE, Lye DC, Agrawal R, Assessing Viral Shedding and Infectivity of Tears in Coronavirus Disease 2019 (COVID-19) Patients, *Ophthalmology* (2020), doi: <https://doi.org/10.1016/j.ophtha.2020.03.026>.

This is a PDF file of an article that has undergone enhancements after acceptance, such as the addition of a cover page and metadata, and formatting for readability, but it is not yet the definitive version of record. This version will undergo additional copyediting, typesetting and review before it is published in its final form, but we are providing this version to give early visibility of the article. Please note that, during the production process, errors may be discovered which could affect the content, and all legal disclaimers that apply to the journal pertain.

© 2020 Published by Elsevier Inc. on behalf of the American Academy of Ophthalmology

Title Page

Title: Assessing Viral Shedding and Infectivity of Tears in Coronavirus Disease 2019 (COVID-19) Patients

Authors (In Order): Ivan Seah Yu Jun, MBBS¹; Danielle E. Anderson, PhD²; Adrian Eng Zheng Kang, BSc²; Lin-Fa Wang, PhD²; Pooja Rao, MBBS⁴, Barnaby Edward Young, MB, BChir^{3,4,5}; David Chien Lye, MBBS^{3,4,5,6}; Rupesh Agrawal, MD^{2,4,5,6,7}

Affiliations

¹National University Hospital, Singapore

²Duke-NUS Medical School, Singapore

³National Centre for Infectious Diseases, Singapore

⁴Tan Tock Seng Hospital, Singapore

⁵Lee Kong Chian School of Medicine, Singapore

⁶Yong Loo Lin School of Medicine, Singapore

⁷Moorfields Eye Hospital, NHS Foundation Trust, London, United Kingdom

Corresponding Author

Associate Professor (Dr) Rupesh Agrawal

Address: 11 Jalan Tan Tock Seng, Singapore 308 433

Email: Rupesh_agrawal@ttsh.com.sg

Contact Number: +65 9061 3202

Fax: + 65 6357 1000

Manuscript word count: 754

Acknowledgements:

This study was supported by the Duke-NUS Signature Research Programme funded by the Ministry of Health, Singapore. We thank all scientific staff who assisted with processing clinical samples in the Duke-NUS Medical School ABSL3 facility, especially Velraj Sivalingam and Randy Foo. The study was supported by the team of physicians, researchers and nursing staff at NCID and in particular we will like to acknowledge the support from research assistants - Ms Ding Ying and Ms Shiau Hui Dong who assisted with clinical data collection. The authors of the manuscript acknowledge no conflicts of interest in the preparation of the manuscript.

Abstract

Ocular transmission of COVID-19 is uncertain. 64 tear samples were collected from 17 COVID-19 patients between Day 3 to Day 20 from initial symptoms. Neither viral culture nor reverse transcription polymerase chain reaction (RT-PCR) detected the virus, suggesting a low risk of ocular transmission.

38

Journal Pre-proof

Main Manuscript

The severe acute respiratory syndrome coronavirus-2 (SARS-CoV-2) has rapidly spread across the globe to cause a pandemic. While it is known to be transmitted via droplets, alternative modes of transmission remain unknown. Transmission through infected ocular tissue or fluid has been a controversy^{1,2}. It is hypothesized that the nasolacrimal system can act as a conduit for viruses to travel from the upper respiratory tract to the eye. Hence, ocular tissue and fluid may represent a potential source of SARS-CoV-2. In this study, we attempted to determine the possibility of transmission through tears by assessing for the presence of SARS-CoV-2 with viral isolation and quantitative reverse transcription polymerase chain reaction (RT-PCR). As patients were being monitored clinically via routine nasopharyngeal swabs (NP), they were compared with tears to further understand patterns of viral shedding.

17 COVID-19 patients were recruited for this prospective study in Singapore after obtaining informed consent. This study was carried out in accord with the Declaration of Helsinki and ethics approved by the Domain Specific Review Board of the National Healthcare Group (NHG) Singapore. NPs were collected routinely for clinical monitoring of patient's condition while tear samples were collected purely for research purposes. On some days, both tears and NPs were collected at the same time. These samples were delivered to different labs for processing.

COVID-19 patients were tested positive by RT-PCR of NPs in a clinical diagnostic laboratory. NPs were collected in universal viral transport media and RNA extraction done using NucliSENS® easyMAG® system (bioMérieux). 55µl of the elute was then used to perform RT-PCR as per manufacturer's instructions using the A*STAR FORTITUDE kit (Accelerate

Technologies Pte .Ltd, Singapore). The limit of detection was estimated to be <25copies of RNA.

Tears were sampled by a senior consultant ophthalmologist using Schirmer's test strip at varying timepoints between Day 3 and 20 after the initial development of symptoms. Caution was taken to prevent contamination of samples. The Schirmer's strip tear collection method was previously validated in other studies³. Samples from both eyes were taken and analysed separately. Collected strips were placed into individual falcon tubes of universal viral transport media. Samples were delivered to a research laboratory for processing. Samples were used to inoculate Vero-E6 cells (ATCC®CRL-1586TM). After 4 days of incubation, cells were observed for the presence of cytopathic effect (CPE). Total RNA was extracted from all samples using E.Z.N.A. Total RNA Kit I (Omega Bio-tek) according to the manufacturer's instructions and samples were analysed by real-time quantitative reverse transcription-PCR (RT-qPCR) for the detection of SARS-CoV-2 as previously described⁴.

Clinical data including age, sex, symptoms, nasopharyngeal swab results were collected from electronic health records and correlated with RT-PCR results. Ocular symptoms which were assessed include red eye, tearing, blurring of vision, discharge and colour desaturation. These symptoms were chosen based on the ocular manifestations of other coronaviruses known to infect humans and animals². Other symptoms of COVID-19 assessed include fever, cough, shortness of breath, rhinorrhea and sore throat.

Of the 17 patients recruited, none presented with ocular symptoms. However, 1 patient developed conjunctival injection and chemosis during the stay in the hospital (**Table 1 available at www.aaojournal.org**). 14 patients presented with upper respiratory tract symptoms including cough, rhinorrhea and sore throat.

A total of 64 samples were taken over the study period, with 12, 28 and 24 samples taken from first, second and third week of initial symptoms respectively. All were tested negative for the SARS-CoV-2 on viral isolation and RT-PCR. Tear results were compared with NP results as shown in **Figure 1**. Ct values of NP swabs were featured.

To our knowledge, this is the first study comparing viral shedding in tears with NP results during the course of COVID-19 infection. A previous study showed positive SARS-CoV-2 RT-PCR results from a patient's tears, but isolation of the virus was unsuccessful⁵. In this study, there was no evidence of SARS-CoV-2 shedding in tears through the course of the disease. Viral load detected in nasal and throat swabs are elevated for a period of approximately 2 weeks from the onset of COVID-19 symptoms⁶. In this study, the tear sampling timepoints cover these 2 weeks of active infection, providing a good representation of the full disease course. All tear samples tested negative even when NPs continued to test positive. Furthermore, patients with symptoms of upper respiratory tract infections did not demonstrate any viral shedding in tears, suggesting the hypothesis of the lacrimal duct as a viral conduit may not be true. Most importantly, only one patient developed ocular symptoms during the disease course and no evidence of SARS-CoV-2 could be found in the tear samples. This suggests that transmission through tears regardless of the phase of infection is likely to be low.

The study had several limitations. Firstly, the samples were analysed in different laboratories utilising two different assays. As the NPs were utilised in the clinical setting to monitor disease progression, they were analysed in a clinical diagnostics lab while the tear samples were analysed in a research lab. While the limit of detection for the research lab was not assessed due to logistical limitations, it should be noted that the tear samples were

incubated with Vero-E6 cells for 4 days prior to obtaining the RNA for RT-PCR. If SARS-CoV-2 existed in the samples, CPE would have been observed even in a false negative RT-PCR result. We observed neither CPE nor a positive RT-PCR result, thereby the likelihood of SARS-CoV-2 being found in the tear samples is still low. Secondly, only tears were sampled rather than conjunctival tissue. In the pandemic setting, COVID-19 patients are already emotionally distraught with their diagnosis. Hence, conjunctival tissue sampling was avoided to reduce patient distress. Despite this, we believe that our results do highlight a low risk of ocular transmission. In the acute infection of conjunctival cells, cells die through viral-mediated lysis or from immune reactions. Cell death will release viral material into tears which can still be detected via RT-PCR. Thirdly, the study had a small sample size due to the logistical limitations of the outbreak response. These patients also usually present a few days after symptom development, making sampling during early infection difficult. Finally, only 1 patient had ocular symptoms in our study. However, studying patients with ocular symptoms can be difficult. In a study of 1099 COVID-19 patients, only 0.8% developed conjunctival congestion⁷.

The results from this study suggests that the risk of SARS-CoV-2 transmission through tears is low. However, further definitive mechanistic studies are required. SARS-CoV-2 has been known to infect cells via ACE2 receptors. More studies are required to definitely prove the presence of ACE2 on corneal and conjunctival cells. Future studies involving more patients with ocular symptoms should also be considered. Finally, future studies should consider the association between serum viral load and viral shedding in tears. Unfortunately, no blood samples were analysed for this experiment as they were not routine clinical investigation in the management of patients.

References

1. Lu CW, Liu XF, Jia ZF. 2019-nCoV transmission through the ocular surface must not be ignored. *Lancet*. 2020.
2. Seah I, Agrawal R. Can the Coronavirus Disease 2019 (COVID-19) Affect the Eyes? A Review of Coronaviruses and Ocular Implications in Humans and Animals. *Ocul Immunol Inflamm*. 2020:1-5.
3. Lee SY, Kim MJ, Kim MK, Wee WR. Comparative analysis of polymerase chain reaction assay for herpes simplex virus 1 detection in tear. *Korean J Ophthalmol*. 2013 Oct;27(5):316-21. doi: 10.3341/kjo.2013.27.5.316. Epub 2013 Sep 10.
4. Corman VM, Landt O, Kaiser M, et al. Detection of 2019 novel coronavirus (2019-nCoV) by real-time RT-PCR. *Euro Surveill*. 2020;25(3):2000045.
5. Xia J, Tong J, Liu M, Shen Y, Guo D. Evaluation of coronavirus in tears and conjunctival secretions of patients with SARS-CoV-2 infection. *J Med Virol*. 2020.
6. Zou L, Ruan F, Huang M, et al. SARS-CoV-2 Viral Load in Upper Respiratory Specimens of Infected Patients. *N Engl J Med*. 2020.
7. Guan WJ, Ni ZY, Hu Y, et al. Clinical Characteristics of Coronavirus Disease 2019 in China. *N Engl J Med*. 2020.

Figure Legends

Figure 1: Comparison of Tear Samples and Nasopharyngeal Swab Samples Over Course of COVID-19 Illness

CT results of all nasopharyngeal swabs are displayed. All tear samples were tested negative for on both viral isolation & RT-PCR. These results were labelled by a red coloured box.

