

RECOMMENDATIONS

RECOMMENDATIONS

1. 5-fluorouracil is good tool for treatment and prevention of problematic scars. It is effective, cheap and simple in use with no significant side effect.
2. 5-fluorouracil intra scar injection must not be used in pregnant and in patient with bone marrow depression.
3. Intra marginal excision of keloid give better result than extra marginal excision.
4. A combination of clinical scoring with histological data provided better verification of the overall response to this treatment modality.
5. After surgical incision of keloids, the skin is better closed using interrupted stitches than using continuous intra dermal stitch. The latter causes irritation of the reticular dermis and induces more fibroblastic reaction.
6. Further studies are required to standardize the dose of 5 fluorouracil injection particularly in extensive scars.
7. 5fluorouracil has no role in extensive dermal scar (widened scar).

REFERENCES

REFERENCES

1. Batra RS. Surgical Techniques for Scar Revision. *Skin Therapy Lett* 2005; 10: 4-7.
2. Swanson JR. Anatomy and Histology of the Skin Contents. 1996; 45: 356-64.
3. Madani S, Huilgol SC, Carruthers A. Unplanned incomplete Mohs micrographic surgery. *JAAD* 2000; 42: 814-9.
4. Leaper DJ, Harding KG. Wounds: Biology and Management. Oxford: Oxford University Press. 1998.
5. Cooper P. A review of different wound types and their principles of management in Wound Healing: A systematic approach to advanced wound healing and management. UK: Cromwell Press, 2005.
6. Gilmore MA. Phases of wound healing. *Dimens Oncol Nurs* 1991; 5: 32-4.
7. Maxson S, Lopez EA, Yoo D, Danilkovitch-Miagkova A, Leroux MA. Concise review: role of mesenchymal stem cells in wound repair. *Stem Cells Transl Med* 2012; 1: 142-9.
8. Wikipedia. Wound healing. Wikipedia. 2013. Available at: http://www.en.wikipedia.org/wiki/Wound_healing.
9. Romo T, Al Moutran H, Pearson JM, Yalamanchili H, Pafford W, Zoumalan RA. Skin Wound Healing. *Medscape* 2012. Available at: <http://www.emedicine.medscape.com/article/884594-overview>.
10. 4 Stages of Healing. *Curad*. 2013. Available at: <http://www.curad.com/firstaid/stages.asp>.
11. Mathieu D, Linke JC, Wattel F. Non-healing wounds. In: Mathieu DE, (ed). *Handbook on hyperbaric medicine*. Netherlands: Springer, 2006. 401-27.
12. Broughton G 2nd, Janis JE, Attinger CE. The basic science of wound healing. *Plast Reconstr Surg* 2006; 117(Suppl 7): 12S-34S.
13. Campos AC, Groth AK, Branco AB. Assessment and nutritional aspects of wound healing. *Curr Opin Clin Nutr Metab Care* 2008; 11: 281-8.
14. Gosain A, DiPietro LA. Aging and wound healing. *World J Surg* 2004; 28: 321-6.
15. Meszaros AJ, Reichner JS, Albina JE. Macrophage-induced neutrophil apoptosis. *J Immunol* 2000; 165: 435-41.
16. Mosser DM, Edwards JP. Exploring the full spectrum of macrophage activation. *Nat Rev Immunol* 2008; 8: 958-69.
17. Swift ME, Burns AL, Gray KL, DiPietro LA. Age-related alterations in the inflammatory response to dermal injury. *J Invest Dermatol* 2001; 117: 1027-35.
18. Park JE, Barbul A. Understanding the role of immune regulation in wound healing. *Am J Surg* 2004; 187: 11-6.
19. Gowronska-Kozak B, Bogacki M, Rim JS, Monroe WT, Manuel JA. Scarless skin repair in immunodeficient mice. *Wound Repair Regen* 2006; 14: 265-76.

20. Jameson J, Havran WL. Skin gammadelta T-cell functions in homeostasis and wound healing. *Immunol Rev* 2007; 215: 114-22.
21. Mills RE, Taylor KR, Podshivalova K, McKay DB, Jameson JM. Defects in skin gamma delta T cell function contribute to delayed wound repair in rapamycin-treated mice. *J Immunol* 2008; 181: 3974-83.
22. Cha J, Falanga V. Stem cells in cutaneous wound healing. *Clin Dermatol* 2007; 25: 73-8.
23. Rea S, Giles NL, Webb S, Adcroft KF, Evill LM, Strickland DH, et al. Bone marrow-derived cells in the healing burn wound—more than just inflammation. *Burns* 2009; 35: 356-64.
24. Wu Y, Wang J, Scott PG, Tredget EE. Bone marrow-derived stem cells in wound healing: a review. *Wound Repair Regen* 2007; 15(Suppl 1): S18-S26.
25. Liu ZJ, Velazquez OC. Hyperoxia, endothelial progenitor cell mobilization, and diabetic wound healing. *Antioxid Redox Signal* 2008; 10: 1869-82.
26. Bishop A. Role of oxygen in wound healing. *J Wound Care* 2008; 17: 399-402.
27. Rodriguez PG, Felix FN, Woodley DT, Shim EK. The role of oxygen in wound healing: a review of the literature. *Dermatol Surg* 2008; 34: 1159-69.
28. Tandara AA, Mustoe TA. Oxygen in wound healing—more than a nutrient. *World J Surg* 2004; 28: 294-300.
29. Edwards R, Harding KG. Bacteria and wound healing. *Curr Opin Infect Dis* 2004; 17: 91-6.
30. Menke NB, Ward KR, Witten TM, Bonchev DG, Diegelmann RF. Impaired wound healing. *Clin Dermatol* 2007; 25: 19-25.
31. Davis SC, Ricotti C, Cazzaniga A, Welsh E, Eaglstein WH, Mertz PM. Microscopic and physiologic evidence for biofilm-associated wound colonization in vivo. *Wound Repair Regen* 2008; 16: 23-9.
32. Bransholt T, Kirketerp-Moller K, Jensen P, Kit M, Krogfelt K, Phipps R, et al. Why chronic wounds won't heal: a novel hypothesis. *Wound Repair Regen* 2008; 1: 2-10.
33. Keylock KT, Vieira VJ, Wallig MA, DiPietro LA, Schrementi M, Woods JA. Exercise accelerates cutaneous wound healing and decreases wound inflammation in aged mice. *Am J Physiol Regul Integr Comp Physiol* 2008; 294: R179-R84.
34. Emery CF, Kiecolt-Glaser JK, Glaser R, Malarkey WB, Frid DJ. Exercise accelerates wound healing among healthy older adults: a preliminary investigation. *J Gerontol Med Sci* 2005; 60: 1432-6.
35. Gilliver SC, Ashworth JJ, Ashcroft GS. The hormonal regulation of cutaneous wound healing. *Clin Dermatol* 2007; 25: 56-62.
36. Hardman MJ, Ashcroft GS. Estrogen, not intrinsic aging, is the major regulator of delayed human wound healing in the elderly. *Genome Biol* 2008; 9: R80.
37. Glaser R, Kiecolt-Glaser JK. Stress-induced immune dysfunction: implications for health. *Nat Rev Immunol* 2005; 5: 243-51.

38. Vileikyte L. Stress and wound healing. *Clin Dermatol* 2007; 25: 49-55.
39. Godbout JP, Glaser R. Stress-induced immune dysregulation: implications for wound healing, infectious disease and cancer. *J Neuroimmune Pharmacol* 2006; 1: 421-7.
40. Boyapati L, Wang HL. The role of stress in periodontal disease and wound healing. *Periodontol* 2000 2007; 44: 195-210.
41. Marucha PT, Kiecolt-Glaser JK, Favagehi M. Mucosal wound healing is impaired by examination stress. *Psychosom Med* 1998; 60: 362-5.
42. Sternberg EM. Neural regulation of innate immunity: a coordinated nonspecific host response to pathogens. *Nat Rev Immunol* 2006; 6: 318-28.
43. Brem H, Tomic-Canic M. Cellular and molecular basis of wound healing in diabetes. *J Clin Invest* 2007; 117: 1219-22.
44. Vincent AM, Russell JW, Low P, Feldman EL. Oxidative stress in the pathogenesis of diabetic neuropathy. *Endocr Rev* 2004; 25: 612-28.
45. Huijberts MS, Schaper NC, Schalkwijk CG. Advanced glycation end products and diabetic foot disease. *Diabetes Metab Res Rev* 2008; 24(Suppl 1): S19-S24.
46. Woo K, Ayello EA, Sibbald RG. The edge effect: current therapeutic options to advance the wound edge. *Adv Skin Wound Care* 2007; 20: 99-117.
47. Sibbald RG, Woo KY. The biology of chronic foot ulcers in persons with diabetes. *Diabetes Metab Res Rev* 2008; 24(Suppl 1): 25-30.
48. Loots MA, Lamme EN, Zeegelaar J, Mekkes JR, Bos JD, Middelkoop E. Differences in cellular infiltrate and extracellular matrix of chronic diabetic and venous ulcers versus acute wounds. *J Invest Dermatol* 1998; 111: 850-7.
49. Gallagher KA, Liu ZJ, Xiao M, Chen H, Goldstein LJ, Buerk DG, et al. Diabetic impairments in NO-mediated endothelial progenitor cell mobilization and homing are reversed by hyperoxia and SDF-1 alpha. *J Clin Invest* 2007; 117: 1249-59.
50. Quattrini C, Jeziorska M, Boulton AJ, Malik RA. Reduced vascular endothelial growth factor expression and intra-epidermal nerve fiber loss in human diabetic neuropathy. *Diabetes Care* 2008; 31: 140-5.
51. Kirchner LM, Meerbaum SO, Gruber BS, Knoll AK, Bulgrin J, Taylor RA, et al. Effects of vascular endothelial growth factor on wound closure rates in the genetically diabetic mouse model. *Wound Repair Regen* 2003; 11: 127-31.
52. Galiano RD, Tepper OM, Pelo CR, Bhatt KA, Callaghan M, Bastidas N, et al. Topical vascular endothelial growth factor accelerates diabetic wound healing through increased angiogenesis and by mobilizing and recruiting bone marrow-derived cells. *Am J Pathol* 2004; 164: 1935-47.
53. Gakowska H, Olszewski WL, Wojewodzka U, Rosinski G, Karnafel W. Neurogenic factors in the impaired healing of diabetic foot ulcers. *J Surg Res* 2006; 134: 252-8.
54. Franz MG, Steed DL, Robson MC. Optimizing healing of the acute wound by minimizing complications. *Curr Probl Surg* 2007; 44: 691-763.

55. Wagner AE, Huck G, Stiehl DP, Jelkmann W, Hellwig-Bürigel T. Dexamethasone impairs hypoxia-inducible factor-1 function. *Biochem Biophys Res Commun* 2008; 372: 336-40.
56. Hofman D, Moore K, Cooper R, Eagle M, Cooper S. Use of topical corticosteroids on chronic leg ulcers. *J Wound Care* 2007; 16: 227-30.
57. Pieringer H, Stuby U, Biesenbach G. Patients with rheumatoid arthritis undergoing surgery: how should we deal with antirheumatic treatment? *Semin Arthritis Rheum* 2007; 36: 278-86.
58. Dong YL, Fleming RYD, Yan TZ, Herndon DN, Waymack JP. Effect of ibuprofen on the inflammatory response to surgical wounds. *J Trauma* 1993; 35: 340-3.
59. Dvivedi S, Tiwari SM, Sharma A. Effect of ibuprofen and diclofenac sodium on experimental wound healing. *Indian J Exp Biol* 1997; 35: 1243-5.
60. Krischak GD, Augat P, Claes L, Kinzler L, Beck A. The effects of non-steroidal anti-inflammatory drug application on incisional wound healing in rats. *J Wound Care* 2007; 16: 76-8.
61. Jones MK, Wang H, Peskar BM, Levin E, Itani RM, Sarfeh II, et al. Inhibition of angiogenesis by nonsteroidal anti-inflammatory drugs: insight into mechanisms and implications for cancer growth and ulcer healing. *Nat Med* 1999; 5: 1418-23.
62. Price P, Fogh K, Glynn C, Krasner DL, Osterbrink J, Sibbald RG. Why combine a foam dressing with ibuprofen for wound pain and moist wound healing? *Int Wound J* 2007; 4(Suppl 1): 1-3.
63. Waldron DR, Zimmerman-Pope N. Superficial skin wounds. In: Slatter DH, (ed). *Textbook of small animal surgery*. NY: Saunders, 2003. 260-71.
64. Lawrence WT, Talbot TL, Norton JA. Preoperative or postoperative doxorubicin hydrochloride (adriamycin): which is better for wound healing? *Surgery* 1986; 100: 9-13.
65. Kolb BA, Buller RE, Connor JP, DiSaia PJ, Berman ML. Effects of early postoperative chemotherapy on wound healing. *Obstet Gynecol* 1992; 79: 988-92.
66. Lemmens L, Claes V, Uzzell M. Managing patients with metastatic colorectal cancer on bevacizumab. *Br J Nurs* 2008; 17: 944-9.
67. Scappaticci FA, Fehrenbacher L, Cartwright T, Hainsworth JD, Heim W, Berlin J, et al. Surgical wound healing complications in metastatic colorectal cancer patients treated with bevacizumab. *J Surg Oncol* 2005; 91: 173-80.
68. Wilson JA, Clark JJ. Obesity: impediment to postsurgical wound healing. *Adv Skin Wound Care* 2004; 17: 426-35.
69. Anaya DA, Dellinger EP. The obese surgical patient: a susceptible host for infection. *Surg Infect (Larchmt)* 2006; 7: 473-80.
70. Greco JA 3rd, Castaldo ET, Nanney LB, Wendel JJ, Summitt JB, Kelly KJ, et al. The effect of weight loss surgery and body mass index on wound complications after abdominal contouring operations. *Ann Plast Surg* 2008; 61: 235-42.

71. Momeni A, Heier M, Bannasch H, Stark GB. Complications in abdominoplasty: a risk factor analysis. *J Plast Reconstr Aesthet Surg* 2009; 62: 1250-4.
72. Juge-Aubry CE, Henrichot E, Meier CA. Adipose tissue: a regulator of inflammation. *Best Pract Res Clin Endocrinol Metab* 2005; 19: 547-66.
73. Calabro P, Yeh ET. Obesity, inflammation, and vascular disease: the role of the adipose tissue as an endocrine organ. *Subcell Biochem* 2007; 42: 63-91.
74. Wozniak SE, Gee LL, Wachtel MS, Frezza EE. Adipose tissue: the new endocrine organ? A review article. *Dig Dis Sci* 2009; 54: 1847-56.
75. Nieman DC, Henson DA, Nehlsen-Cannarella SL, Ekkens M, Utter AC, Butterworth DE, et al. Influence of obesity on immune function. *J Am Diet Assoc* 1999; 99: 294-9.
76. Fontana L, Eagon JC, Colonna M, Klein S. Impaired mononuclear cell immune function in extreme obesity is corrected by weight loss. *Rejuvenation Res* 2007; 10: 41-6.
77. Mello VD, Kolehmainen M, Schwab U, Mager U, Laaksonen DE, Pulkkinen L, et al. Effect of weight loss on cytokine messenger RNA expression in peripheral blood mononuclear cells of obese subjects with the metabolic syndrome. *Metabolism* 2008; 57: 192-9.
78. Gentilello LM, Cobean RA, Walker AP, Moore EE, Wertz MJ, Dellinger EP. Acute ethanol intoxication increases the risk of infection following penetrating abdominal trauma. *J Trauma* 1993; 34: 669-74.
79. Szabo G, Mandrekar P. A recent perspective on alcohol, immunity, and host defense. *Alcohol Clin Exp Res* 2009; 33: 220-32.
80. Rivara FP, Jurkovich GJ, Gurney JG, Seguin D, Fligner CL, Ries R, et al. The magnitude of acute and chronic alcohol abuse in trauma patients. *Arch Surg* 1993; 128: 907-12.
81. Madan AK, Yu K, Beech DJ. Alcohol and drug use in victims of life-threatening trauma. *J Trauma* 1999; 47: 568-71.
82. Choudhry MA, Chaudry IH. Alcohol intoxication and post-burn complications. *Front Biosci* 2006; 11: 998-1005.
83. Greiffenstein P, Molina PE. Alcohol-induced alterations on host defense after traumatic injury. *J Trauma* 2008; 64: 230-40.
84. Radek KA, Kovacs EJ, DiPietro LA. Matrix proteolytic activity during wound healing: modulation by acute ethanol exposure. *Alcohol Clin Exp Res* 2007; 31: 1045-52.
85. Radek KA, Kovacs EJ, Gallo RL, DiPietro LA. Acute ethanol exposure disrupts VEGF receptor cell signaling in endothelial cells. *Am J Physiol Heart Circ Physiol* 2008; 295: 174-84.
86. Radek KA, Matthies AM, Burns AL, Heinrich SA, Kovacs EJ, Dipietro LA. Acute ethanol exposure impairs angiogenesis and the proliferative phase of wound healing. *Am J Physiol Heart Circ Physiol* 2005; 289: H1084-H90.

87. Fitzgerald DJ, Radek KA, Chaar M, Faunce DE, DiPietro LA, Kovacs EJ. Effects of acute ethanol exposure on the early inflammatory response after excisional injury. *Alcohol Clin Exp Res* 2007; 31: 317-23.
88. Siana JE, Rex S, Gottrup F. The effect of cigarette smoking on wound healing. *Scand J Plast Reconstr Surg Hand Surg* 1989; 23: 207-9.
89. Jensen JA, Goodson WH, Hopf HW, Hunt TK. Cigarette smoking decreases tissue oxygen. *Arch Surg* 1991; 126: 1131-4.
90. Ahn C, Mulligan P, Salcido RS. Smoking—the bane of wound healing: biomedical interventions and social influences. *Adv Skin Wound Care* 2008; 21: 227-38.
91. Chan LK, Withey S, Butler PE. Smoking and wound healing problems in reduction mammoplasty: is the introduction of urine nicotine testing justified? *Ann Plast Surg* 2006; 56: 111-5.
92. Levin L, Schwartz-Arad D. The effect of cigarette smoking on dental implants and related surgery. *Implant Dent* 2005; 14: 357-61.
93. Balaji SM. Tobacco smoking and surgical healing of oral tissues: a review. *Indian J Dent Res* 2008; 19: 344-8.
94. Sørensen LT, Jørgensen S, Petersen LJ, Hemmingsen U, Bülow J, Loft S, et al. Acute effects of nicotine and smoking on blood flow, tissue oxygen, and aerobic metabolism of the skin and subcutis. *J Surg Res* 2009; 152: 224-30.
95. McMaster SK, Paul-Clark MJ, Walters M, Fleet M, Anandarajah J, Sriskandan S, et al. Cigarette smoke inhibits macrophage sensing of Gram-negative bacteria and lipopolysaccharide: relative roles of nicotine and oxidant stress. *Br J Pharmacol* 2008; 153: 536-43.
96. Lauerman CJ. Surgical patient education related to smoking. *AORN J* 2008; 87: 599-609.
97. Jacobi J, Jang JJ, Sundram U, Dayoub H, Fajardo LF, Cooke JP. Nicotine accelerates angiogenesis and wound healing in genetically diabetic mice. *Am J Pathol* 2002; 161: 97-104.
98. Morimoto N, Takemoto S, Kawazoe T, Suzuki S. Nicotine at a low concentration promotes wound healing. *J Surg Res* 2008; 145: 199-204.
99. Arnold M, Barbul A. Nutrition and wound healing. *Plast Reconstr Surg* 2006; 117(Suppl 7): 42S-58S.
100. Shepherd AA. Nutrition for optimum wound healing. *Nurs Stand* 2003; 18: 55-8.
101. Gogia PP. Physiology of wound healing. In: Gogia PP (ed). *Clinical wound management*. Thorofare, NJ: Slack Incorporated, 1995. 8-12.
102. Tong BC, Barbul A. Cellular and physiological effects of arginine. *Mini Rev Med Chem* 2004; 4: 823-32.
103. Costa MA, Campos AC, Coelho JC, de Barros AM, Matsumoto HM. Oral glutamine and the healing of colonic anastomoses in rats. *JPEN J Parenter Enteral Nutr* 2004; 27: 182-5.

104. McDaniel JC, Belury M, Ahijevych K, Blakely W. Omega-3 fatty acids effect on wound healing. *Wound Repair Regen* 2008; 16: 337-45.
105. Shingel KI, Faure MP, Azoulay L, Roberge C, Deckelbaum RJ. Solid emulsion gel as a vehicle for delivery of polyunsaturated fatty acids: implications for tissue repair, dermal angiogenesis and wound healing. *J Tissue Eng Regen Med* 2008; 2: 383-93.
106. Burgess C. Topical vitamins. *J Drugs Dermatol* 2008; 7(Suppl 7): s2-s6.
107. Khoosal D, Goldman RD. Vitamin E for treating children's scars. Does it help reduce scarring? *Can Fam Physician* 2006; 52: 855-6.
108. Heyman H, Van De Looverbosch DE, Meijer EP, Schols JM. Benefits of an oral nutritional supplement on pressure ulcer healing in long-term care residents. *J Wound Care* 2008; 17: 476-8.
109. Brodland D. Complex Closures. In: Ratz JL (ed). *Textbook of Dermatologic Surgery*. Philadelphia: Lippincott-Raven, 1998. 183-200.
110. Schweinfurth JM, Fedok F. Avoiding pitfalls and unfavorable outcomes in scar revision. *Facial Plast Surg* 2001; 17: 273-8.
111. Atiyeh BS, Costagliola M, Hayek SN. Keloid or hypertrophic scar: the controversy: review of the literature. *Ann Plast Surg* 2005; 54: 676-80.
112. Berman B, Flores F. Comparison of a silicone gel-filled cushion and silicon gel sheeting for the treatment of hypertrophic or keloid scars. *Dermatol Surg* 1999; 25: 484-6.
113. Alibert JLM. Quelques recherches sur la cheloide. *Mem Soc Med d'Emul* 1817; 744.
114. Alhady SM, Sivanantharajah K. Keloids in various races. A review of 175 cases. *Plast Reconstr Surg* 1969; 44: 564-6.
115. Marneros AG, Norris JE, Watanabe S, Reichenberger E, Olsen BR. Genome scans provide evidence for keloid susceptibility loci on chromosomes 2q23 and 7p11. *J Invest Dermatol* 2004; 122: 1126-32.
116. Lee JY, Yang CC, Chao SC, Wong TW. Histopathological differential diagnosis of keloid and hypertrophic scar. *Am J Dermatopathol* 2004; 26: 379-84.
117. Berman B. Keloid and Hypertrophic Scar Treatment & Management. 2014. Available at: <http://emedicine.medscape.com/article/1057599-treatment>.
118. Kokoska MS, Meyers AD. Hypertrophic Scarring and Keloids. 2012. Available at: emedicine.medscape.com/article/876214-overview.
119. Kischer CW, Brody GS. Structure of the collagen nodule from hypertrophic scars and keloids. *Scan Electron Microsc* 1981; 371-6.
120. Wilhelmi BJ, Molnar JA. Widened and Hypertrophic Scar Healing. 2013. Available at: <http://emedicine.medscape.com/article/1298541-overview>.
121. Wilhelmi BJ, Blackwell SJ, Phillips LG. Langer's lines: to use or not to use. *Plast Reconstr Surg* 1999; 104: 208-14.
122. Moshref SS, Mufti ST. Keloid and Hypertrophic Scars: Comparative Histopathological and Immunohistochemical Study. Department of Surgery, Division of Plastic Surgery and 1 Department of Pathology, Faculty of Medicine, King Abdulaziz University, Jeddah, Saudi Arab.

123. Li Z, Dranoff JA, Chan EP, Uemura M, Sévigny J, Wells RG. Transforming growth factor-beta and substrate stiffness regulate portal fibroblast activation in culture. *Hepatology* 2007; 46: 1246-56.
124. Peyton SR, Putnam AJ. Extracellular matrix rigidity governs smooth muscle cell motility in a biphasic fashion. *J Cell Physiol* 2005; 204: 198-209.
125. Hayashi T, Furukawa H, Oyama A, Funayama E, Saito A, Murao N, et al. A New Uniform Protocol of Combined Corticosteroid Injections and Ointment Application Reduces Recurrence Rates After Surgical Keloid/Hypertrophic Scar Excision. *Dermatol Surg* 2012; 38: 893-7
126. Al Aradi IK, Alawadhi SA, Alkhawaja FA. Earlobe keloids: a pilot study of the efficacy of keloidectomy with core fillet flap and adjuvant intralesional corticosteroids. *Dermatol Surg* 2013; 39: 1514-9.
127. Huang L, Cai YJ, Lung I, Leung BC, Burd A. A study of the combination of triamcinolone and 5-fluorouracil in modulating keloid fibroblasts in vitro. *J Plast Reconstr Aesthet Surg* 2013; 66: e251-9.
128. Berman B, Flores F. Interferons. In: Wolverton SE (ed). *Comprehensive Dermatologic Drug Therapy*. Philadelphia, Pa: WB Saunders, 2001. 339-57.
129. Conejo-Mir JS, Corbi R, Linares M. Carbon dioxide laser ablation associated with interferon alfa-2b injections reduces the recurrence of keloids. *J Am Acad Dermatol* 1998; 39: 1039-40.
130. Lee JH, Kim SE, Lee AY. Effects of interferon-alpha2b on keloid treatment with triamcinolone acetone intralesional injection. *Int J Dermatol* 2008; 47: 183-6.
131. Wittenberg GP, Fabian BG, Bogomilsky JL, Schultz LR, Rudner EJ, Chaffins ML, et al. Prospective, single-blind, randomized, controlled study to assess the efficacy of the 585-nm flashlamp-pumped pulsed-dye laser and silicone gel sheeting in hypertrophic scar treatment. *Arch Dermatol* 1999; 135: 1049-55.
132. Al-Khawajah MM. Failure of interferon-alpha 2b in the treatment of mature keloids. *Int J Dermatol* 1996; 35: 515-7.
133. Davison SP, Mess S, Kauffman LC, Al-Attar A. Ineffective treatment of keloids with interferon alpha-2b. *Plast Reconstr Surg* 2006; 117: 247-52.
134. Pittet B, Rubbia-Brandt L, Desmoulière A, Sappino AP, Roggero P, Guerret S, et al. Effect of gamma-interferon on the clinical and biologic evolution of hypertrophic scars and Dupuytren's disease: an open pilot study. *Plast Reconstr Surg* 1994; 93: 1224-35.
135. Gupta S, Kumar B. Intralesional cryosurgery using lumbar puncture and/or hypodermic needles for large, bulky, recalcitrant keloids. *Int J Dermatol* 2001; 40: 349-53.
136. Har-Shai Y, Sabo E, Rohde E, Hyams M, Assaf C, Zouboulis CC. Intralesional cryosurgery enhances the involution of recalcitrant auricular keloids: a new clinical approach supported by experimental studies. *Wound Repair Regen* 2006; 14: 18-27.

137. Sclafani AP, Gordon L, Chadha M, Romo T 3rd. Prevention of earlobe keloid recurrence with postoperative corticosteroid injections versus radiation therapy: a randomized, prospective study and review of the literature. *Dermatol Surg* 1996; 22: 569-74.
138. Akita S, Akino K, Yakabe A, Imaizumi T, Tanaka K, Anraku K. Combined surgical excision and radiation therapy for keloid treatment. *J Craniofac Surg* 2007; 18: 1164-9.
139. Chaudhry MR, Akhtar S, Duvalsaint F, Garner L, Lucente FE. Ear lobe keloids, surgical excision followed by radiation therapy: a 10-year experience. *Ear Nose Throat J* 1994; 73: 779-81.
140. Berman B, Frankel S, Villa AM, Ramirez CC, Poochareon V, Nouri K. Double-blind, randomized, placebo-controlled, prospective study evaluating the tolerability and effectiveness of imiquimod applied to postsurgical excisions on scar cosmesis. *Dermatol Surg* 2005; 31(11 Pt 1): 1399-403.
141. Kim JH, Kim HJ, Kim YH, Lee SH, Roh MR, Park CS, et al. The combination of copper bromide laser, a 10,600 nm ablative carbon dioxide laser and intralesional triamcinolone for the treatment of hypertrophic thyroidectomy scars. *J Eur Acad Dermatol Venereol* 2012; 26: 125-6.
142. Wagner JA, Paasch U, Bodendorf MO. Treatment of keloids and hypertrophic scars with the triple-mode Er: YAG laser: A pilot study. *Med Laser Appl* 2011; 26: 10-5.
143. Alster T. Laser scar revision: comparison study of 585-nm pulsed dye laser with and without intralesional corticosteroids. *Dermatol Surg* 2003; 29: 25-9.
144. Nouri K, Jimenez GP, Harrison-Balestra C, Elgart GW. 585-nm pulsed dye laser in the treatment of surgical scars starting on the suture removal day. *Dermatol Surg* 2003; 29: 65-73.
145. Wilgus TA, Bergdall VK, Tober KL, Hill KJ, Mitra S, Flavahan NA, et al. The impact of cyclooxygenase-2 mediated inflammation on scarless fetal wound healing. *Am J Pathol* 2004; 165: 753-61.
146. Conologue TD, Norwood C. Treatment of surgical scars with the cryogen-cooled 595 nm pulsed dye laser starting on the day of suture removal. *Dermatol Surg* 2006; 32: 13-20.
147. Manuskiatti W, Wanitphakdeedecha R, Fitzpatrick RE. Effect of pulse width of a 595-nm flashlamp-pumped pulsed dye laser on the treatment response of keloidal and hypertrophic sternotomy scars. *Dermatol Surg* 2007; 33: 152-61.
148. Bellew SG, Weiss MA, Weiss RA. Comparison of intense pulsed light to 595-nm long-pulsed pulsed dye laser for treatment of hypertrophic surgical scars: a pilot study. *J Drugs Dermatol* 2005; 4: 448-52.
149. Alam M, Pon K, Van Laborde S, Kaminer MS, Arndt KA, Dover JS. Clinical effect of a single pulsed dye laser treatment of fresh surgical scars: randomized controlled trial. *Dermatol Surg* 2006; 32: 21-5.

150. Chiu LL, Sun CH, Yeh AT, Torkian B, Karamzadeh A, Tromberg B, et al. Photodynamic therapy on keloid fibroblasts in tissue-engineered keratinocyte-fibroblast co-culture. *Lasers Surg Med* 2005; 37: 231-44.
151. Asawanonda P, Khoo LS, Fitzpatrick TB, Taylor CR. UV-A1 for keloid. *Arch Dermatol* 1999; 135: 348-9.
152. Sasaki T, Holeyfield KC, Uitto J. Doxorubicin-induced inhibition of prolyl hydroxylation during collagen biosynthesis in human skin fibroblast cultures. Relevance to impaired wound healing. *J Clin Invest* 1987; 80: 1735-41.
153. Choi CP, Kim YI, Lee JW, Lee MH. The effect of narrowband ultraviolet B on the expression of matrix metalloproteinase-1, transforming growth factor-beta1 and type I collagen in human skin fibroblasts. *Clin Exp Dermatol* 2007; 32: 180-5.
154. Oiso N, Kawara S, Kawada A. The effectiveness of narrowband ultraviolet B on hypertrophic scar in a patient having an isomorphic phenomenon and vitiligo. *J Eur Acad Dermatol Venereol* 2008; 22: 1003-4.
155. Varga J, Diaz-Perez A, Rosenbloom J, Jimenez SA. PGE2 causes a coordinate decrease in the steady state levels of fibronectin and types I and III procollagen mRNAs in normal human dermal fibroblasts. *Biochem Biophys Res Commun* 1987; 147: 1282-8.
156. Wirohadidjojo YW, Radiono S, Budiyo A, Soebono H. Cellular viability, collagen deposition, and transforming growth factor beta-1 production among ultraviolet B-irradiated keloid fibroblasts. *Aesthetic Plast Surg* 2011; 35: 1050-5.
157. Rossi S. *Australian Medicines Handbook* (2013 ed.). Adelaide: The Australian Medicines Handbook Unit Trust. 2013.
158. Brsted JH. *The Edwin smith surgical Papyrus*. Vol 1. Hieroglyphic Text Translation and Commentart. Chicago Press, 1930. 403-6.
159. Haurani MJ, Foreman K, Yang JJ, Siddiqui A. 5-Fluorouracil treatment of problematic scars. *Plast Reconstr Surg* 2009; 123: 139-48.
160. Bashir MM, Khan FA. Intralesional triamcinolone alone and in combination with 5-fluorouracil for the treatment of Keloid and Hypertrophic scars Muhammad Aslam Khan. *JPMA* 2012; 85: 356-64.

PROTOCOL

CLINICAL AND HISTOPATHOLOGICAL STUDY OF
THE TREATMENT OF PROBLEMATIC SCAR USING
INTRADERMAL INJECTION OF 5-FLUOROURACIL
FOLLOWING SURGICAL EXCISION

دراسة اكلينيكية وهستوباثولوجية لعلاج الندبات المشوهة باستخدام الحقن الموضعي
لعقار خماسي الفلورو يوراسيل بعد استئصالها جراحيا

Protocol of a thesis submitted
to the Faculty of Medicine
University of Alexandria
In partial fulfillment of the
requirements of the degree of
Master of Surgery

خطة بحث مقدمة
لكلية الطب
جامعة الإسكندرية
إيفاء جزئياً
لشروط الحصول على درجة
الماجستير في الجراحة

by

من

Sherif Ibraheem Hegazy
MBBCh, Alex.
Resident
Alexandria University Hospitals
Department of Surgery
Faculty of Medicine
University of Alexandria
2013

شريف ابراهيم حجازي
بكالوريوس الطب والجراحة ، الإسكندرية
طبيب مقيم
مستشفيات جامعة الإسكندرية
قسم الجراحة
كلية الطب
جامعة الإسكندرية
٢٠١٣

لشريف
للصمم
٢٠١٣
٢٠١٣



2.

SUPERVISORS

المشرفون

Prof. Dr. Raouf Mostafa Gomaa

Professor of Plastic, Reconstructive Surgery,
Faculty of Medicine,
University of Alexandria.

أ.د/ رؤوف مصطفى جمعة

أستاذ جراحة التجميل والاصلاح
كلية الطب
جامعة الإسكندرية

Prof. Dr. Iman Labib Salem

Professor of Plastic, Reconstructive Surgery,
Faculty of Medicine,
University of Alexandria.

أ.د/ ايمان لبيب سالم

أستاذ جراحة التجميل والاصلاح
كلية الطب
جامعة الإسكندرية

Prof. Dr. Layla Kamal Younis

Professor of Pathology,
Faculty of Medicine,
University of Alexandria.

أ.د/ ليلي كمال يونس

استاذ الباثولوجي
كلية الطب
جامعة الإسكندرية





ASSISTANT-RESEARSHER

Haide Abd Almonaem El Ngar

4th the grade student,

Faculty of Medicine,

University of Alexandria.

Mobile phone: 01280069292

E-mail: Haide_120@yahoo.com

3.

الباحث المساعد

هايدى عبد المنعم النجار

طالب بالفرقة الرابعة

كلية الطب

جامعة الاسكندرية



INTRODUCTION

Scars arise after almost every dermal injury (rare exceptions include tattoos, superficial scratches, and hopefully venepunctures). Scars are often considered trivial, but they can be disfiguring and aesthetically unpleasant and sometime cause severe itching, tenderness, pain, sleep disturbance, anxiety, depression, and disruption of daily activities. Other psychosocial sequelae include development of post-traumatic stress reactions, loss of self esteem, and stigmatisation, leading to diminished quality of life.

Skin tissue repair results in a broad spectrum of scar types, ranging from a "normal" fine line to a variety of abnormal scars, including widespread scars, atrophic scars, scar contractures, hypertrophic scars, and keloid scars.

Abnormal scars represent failure of the regulatory pathway of fibroblasts proliferation and feedback homeostasis.^(1,2) Some of the proposed mechanisms include altered growth factor regulation, abnormal collagen turnover, familial genetic predisposition, and immune dysfunction.⁽³⁾

The inflammatory phase occurs within minutes after the initial injury, due to the tissue damage, cell death at the site, changes in mechanical tension and release of endogenous antigens and alarmins, such as ADP and ATP. The clotting process occurs to stem the loss of blood and platelets caught in the clot secrete thrombin and fibrin, which further promotes the clotting cascade in addition to the recruitment of inflammatory cells. The inflammatory phase can last for up to days post-injury. Large numbers of neutrophils, polymorphonuclear cells and macrophages enter the wound bed to phagocytose debris and microorganisms found within the injured tissue.⁽⁴⁾





The recruitment of inflammatory cells to the wound is necessary for normal wound healing and induces the release of epidermal growth factor, transforming growth factor- β 1 (TGF β 1) and fibroblast growth factor; these growth factors induce the recruitment, maturation and proliferation of fibroblasts, fibrocytes and myofibroblasts, resulting in the secretion of high levels of collagens and extracellular matrix molecules. During the proliferative stage, tissue granulation starts and the original fibrin clot is replaced with a temporary matrix, composed primarily of collagen, fibronectin and hyaluronic acid, which is slowly replaced by a stronger extracellular matrix in the remodelling phase at later stages.⁽⁴⁾

Keratinocytes proliferate and migrate along the temporary granulated tissue, closing the wound surface and providing additional protection to the wound and laying down laminin and type IV collagen. Endothelial cells promote angiogenesis and reoxygenation of the wound.⁽⁴⁾

During the remodelling stage there is contraction and maturation of the extracellular matrix and this is mediated by myofibroblasts that induce contraction of the wound, and this remodelling process can last for days or from several weeks to up to 1 year, depending on the severity of the wound. During this process, the myofibroblasts initially secrete type III collagen but, as the wound healing progresses, they produce more of the stable type I collagen to reinforce the wound and provide strength to the extracellular matrix. The collagen fibres are then reorganized and crosslinked, increasing fibres strength in the wound.⁽⁴⁾

Although progress has been made in understanding scar pathophysiology, treatment remains unpredictable.⁽⁵⁻⁸⁾ Presently, the response to any accepted scar treatment runs the gamut from minimal to complete.





Treatment can be offered with three courses of action: non-invasive treatment, invasive treatment, and leave alone management.⁽⁹⁾

Non-invasive options include use of compression therapy (such as pressure garments with or without gel sheeting); static and dynamic splints; acrylic casts; masks and clips; application of a variety of oils, lotions, and creams; antihistamine drugs; hydrotherapy; and psychosocial counselling and advice. Silicon sheeting, with or without adhesive, has become popular. Massage therapy is often advocated but lacks evidence of benefit. All the above treatments are empirical. Without proper trials, benefits are difficult to quantify objectively, although even a placebo benefit may be appreciated by patients.⁽⁹⁾

Invasive treatments include surgical excision and resuture. Generally, revision should be considered only if the surgeon thinks that more favourable conditions for wound healing can be provided than on the first occasion (less inflammation, better technique). Intralesional corticosteroid injection is widely used but is prone to complications (fat atrophy, dermal thinning, and pigment changes). Other treatments that have been advocated with variable outcomes include injections of fluorouracil, interferon gamma, and bleomycin, radiotherapy, laser therapy, and cryosurgery.⁽⁹⁾

5-Fluorouracil is a fluorinated pyrimidine that acts as an antimetabolic agent. It inhibits thymidylate synthase and interferes with RNA synthesis and function. It has been used in the treatment of a variety of malignancies because of its effects on rapidly proliferating cells.⁽¹⁰⁻¹⁴⁾

Recent evidence suggests that 5-fluorouracil selectively blocks collagen synthesis, which may augment its antiscar role.⁽¹⁵⁻¹⁸⁾





Many authors quantify treatment outcome using a visual appearance rating scale. Other outcome measurement options include symptom relief and direct scar size measurement. Qualitative descriptive scales are available for scars but are far from being widely accepted.

In an effort to document objective and reproducible findings, scar volume will be used as our primary outcome measure. In addition, because many of the patients presented with scar-related symptoms as their primary complaint, symptom relief was also used as an outcome measure.



[Handwritten mark]

AIM OF THE WORK

The aim of this work is to evaluate the role of the 5-Fluorouracil in the treatment of problematic scars.

[Handwritten signature]

[Handwritten signature]

obeyikaandi.com



PATIENTS

The 5-Flurouracil will be used for the treatment of (20) patients with problematic scars admitted to the Department of Plastic Surgery at Alexandria Main University Hospital.



Obelikaandi.com

METHODS

The 5 Fluorouracil will be used in patients with the following criteria:

- Keloids.
- Extensive dermal scarring.
- Recurrent keloids.
- Scar resistant to management .

Limitations of use:

- Cardiac patient.
- Hepatic patient.
- Patients with depressed bone marrow function.

All patients will be subjected to the following:

- Detailed history taking with stress on history of method and mode of previous trauma.
- Standard Digital Photography.

Management of the problematic scar:

The problematic abnormal scar will be excised extramarginally.

The excised scar will be halved and biopsy will be taken from each one for histopathological examination.

Injection of 5- fluorouracil will be done in the site of half of the scar after healing then every month in the same half for six months.



Other incisional biopsies about 2-3 mm will be taken from the site of the already excised halves after 3 months.

Histopathological evaluation:

Skin biopsies will be obtained from patients with problematic scars before and after treatment.

Tissue specimens will be fixed in 10 % solution of formalin, embedded in paraffin and subsequently stained with Hematoxylin-eosin stain for assessment of degree of fibrosis.

The medical ethics will be considered: the patient should be aware of the examination, patient approval should be obtained and informed consent should be obtained from the patient.

ETHICS OF RESEARCH

Research on human or human products:

- Prospective study: informed consent will be taken from patients. In case of incompetent patients the informed consent will be taken from the guardians.
- Retrospective study: confidentiality of records will be considered.
- DNA/genomic material: informed consent for DNA / genomic test and for research will be taken from patients. No further test will be carried out except with further approval of committee and patients. If the samples will travel outside Egypt the researcher will be responsible for transportation and security approval.
- All drugs used in the research are approved by the Egyptian Ministry of Health.

Research on animal:

- The animal species are appropriate for the test.
 - After test, if animal will suffer, it will be euthanized and properly disposed.
 - After operation, it will have a proper postoperative care.
- 

- 

RESULTS

Data will be collected, tabulated and statistically analyzed using suitable statistical tests.



DISCUSSION

The results of this study will be discussed in view of achievement of the aim, and will be compared with other works in the literature.



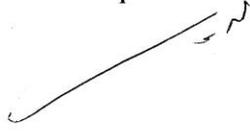

REFERENCES

1. Nakaoka H, Miyauchi S, Miki Y. Proliferating activity of dermal fibroblasts in keloids and hypertrophic scars. *Acta Derm Venereol* 1995; 75:102-4.
2. Luo S, Benathan M, Raffoul W, Panizzon RG, Egloff DV. Abnormal balance between proliferation and apoptotic cell death in fibroblasts derived from keloid lesions. *Plast Reconstr Surg* 2001; 107:87-96.
3. Al-Attar A, Mess S, Thomassen JM, Kauffman CL, Davison SP. Keloid pathogenesis and treatment. *Plast Reconstr Surg* 2006; 117:286-300.
4. Carol M. Artlett. Inflammasomes in wound healing and fibrosis; *The Journal of Pathology* 2013; 2(229):2:157-67.
5. Wang Z, Fong KD, Phan T-T, Lim IJ, Longaker MT, Yang GP. Increased transcriptional response to mechanical strain in keloid fibroblasts due to increased focal adhesion complex formation. *J Cell Physiol* 2006; 206:510-7.
6. Campaner AB, Ferreira LM, Gragnani A, Bruder JM, Cusick JL, Morgan JR. Upregulation of TGF-beta1 expression may be necessary but is not sufficient for excessive scarring. *J Invest Dermatol* 2006; 126:1168-76.
7. Younai S, Nichter LS, Wellisz T, Reinisch J, Nimni ME, Tuan TL. Modulation of collagen synthesis by transforming growth factor-beta in keloid and hypertrophic scar fibroblasts. *Ann Plast Surg* 1994; 33:148-51.

- 

8. Bettinger DA, Yager DR, Diegelmann RF, Cohen IK. The effect of TGF-beta on keloid fibroblast proliferation and collagen synthesis. *Plast Reconstr Surg* 1996; 98:827-33.
 9. Skin scarring A Bayat, specialist registrar in plastic and reconstructive surgery,^a D A McGrouther, professor of plastic, reconstructive and hand surgery,^a and M W J Ferguson, professor^b.
 10. Steering Committee on Clinical Practice Guidelines for the Care and Treatment of Breast Cancer. Clinical practice guidelines for the care and treatment of breast cancer: 8. Adjuvant systemic therapy for women with node-positive breast cancer. *CMAJ* 1998; 158:52-64.
 11. Steering Committee on Clinical Practice Guidelines for the Care and Treatment of Breast Cancer. Clinical practice guidelines for the care and treatment of breast cancer: 8. Volume 123, Number 1 5-Fluorouracil Treatment of Scars 147 Adjuvant systemic therapy for women with node-negative breast cancer. *CMAJ* 1998; 158:43-51.
 12. Macdonald JS. Adjuvant therapy of colon cancer. *CA Cancer J Clin* 1999; 49:202-19.
 13. Brentjens R, Saltz L. Islet cell tumors of the pancreas: The medical oncologist's perspective. *Surg Clin North Am* 2001; 81:527-42.
 14. Sedrakyan A, Meulen J, O'Byrne K, Prendiville J, Hill J, Treasure T. Postoperative chemotherapy for non-small cell lung cancer: A systematic review and meta-analysis. *J Thorac Cardiovasc Surg* 2004; 128:414-9.
- 

- 

- 

- 

15. Bulstrode NW, Muder V, McGrouther DA, Grobbelaar AO, Cambrey AD. 5-Fluorouracil selectively inhibits collagen synthesis. *Plast Reconstr Surg* 2005; 116:209-21.
 16. Kelly AP. Medical and surgical therapies for keloids. *Dermatol Ther* 2004; 17:212-8.
 17. Shaffer JJ, Taylor SC, Cook-Bolden F. Keloidal scars: A review with a critical look at therapeutic options. *J Am Acad Dermatol* 2002; 46:63-97.
 18. Draaijers LJ, Tempelman FRH, Botman YAM. The patient and observer scar assessment scale: A reliable and feasible tool for scar evaluation. *Plast Reconstr Surg* 2004; 113:1960-5.
- 

- 

- 

ARABIC SUMMERY

الملخص العربي

تحدث الندبات الجلدية نتيجة مضاعفات أثناء التئام الجروح ما بعد أنواع مختلفة من الاصابات. بالإضافة إلى الاسباب التجميلية، قد تكون الندبات حاككة و قد تحد من نطاق الحركة. بعض المرضى وجروح معينة هم أكثر عرضة لتكوين هذه الندبات. سبب هذه الندبات غير معروف. وقد اقترحت عدة نظريات، رغم أن أيا منها لم يتم اثباته

علاج هذه الندبات صعب للغاية. وقد وجدة علاجات متعددة في الماضي مع درجات متفاوتة من النجاح. وقد ثبت استجابة الندبات للعلاج ببلضغط، والحقن الموضعي للكورتيزون، والعلاج الكيميائي والإشعاع، والسيليكون الموضعي، وحمض الريتينيك والعلاج بالليزر. ولكن حتى الآن لا توجد طريقة العلاج المقبولة عالميا والتي ينتج عنه اختفاء الندبات.

وكان الهدف من هذا العمل تقييم فعالية الحقن الموضعي من عقار خماسي فلورويوراسيل. دواء العلاج الكيميائي، على الندبات الجراحية

شملت هذه الدراسة 20 مريضا مقسمة إلى ثلاث مجموعات على حسب نوع الندبات .

- المجموعة 1: تشمل (9) من المرضى الذين تم استئصال الندبات التغلظية المخليبه جراحيا (the keloid) وعلاجها بعد ذلك عن طريق الحقن الموضعي لعقار خماسي الفلورويوراسيل على الفترات الخاصة وفقا للبروتوكول المقترح.
- المجموعة 2: تشمل (8) من المرضى الذين تم استئصال الندبات التضخمية جراحيا (hypertrophic scars) وعلاجها بعد ذلك عن طريق الحقن الموضعي لعقار خماسي الفلورويوراسيل على الفترات الخاصة وفقا للبروتوكول المقترح .

- المجموعة 3: تشمل (3) من المرضى الذين تم استئصال الندبات العريضة (widened scars) جراحيا وعلاجها بعد ذلك عن طريق الحقن الموضعي لعقار خماسي الفلورويوراسيل على الفترات الخاصة وفقا للبروتوكول المقترح.

واستند التحليل النهائي على المقارنات بين نصف الجرح الذي تم حقنه بعقار خماسي الفلورويوراسيل ونصف الجرح الذي لم يتم حقنه في نفس المريض. تم تقييم الاستجابة للعلاج بعد تتبع عشرة أشهر تتبعا اكلينيكيًا وباثولوجيا عن طريق ت.حالييل الانسجه

التقييم الاكلينيكي للعلاج يعتمد على 4 علامات وأعراض اكلينيكيه من الندبات التي شملت سمك، مرونة، الأوعية الدموية وتصبغ ندبة الناتجة عن ذلك. ويقدر التأثير الكلي على تحسين هذه النتائج ومتدرج كما يلي (جيد) (تم تحسين 3 أو 4 من هذه العلامات والأعراض) (المتوسط) (إذا تم التحسن في اثنين من هذه الاعراض) و (الضعيف) (إن لم يحدث أي تحسن أو حدث تحسن في واحد فقط من هذه الأعراض). تم جدول النتيجة وتم تحليلها إحصائيا.

ونتيجة هذا العمل أفضل من مثيلاتها من الدراسات المماثلة. وأظهر تقييم النتائج الإجمالية للمرضى في العمل الحالي استجابة جيدة في 75% من المرضى متوسط الاستجابة في 10% وضعف الاستجابة في ال 15% الباقية في النصف الذي تم حقنه. في النصف الذي لم يتم حقنه. الراحه أظهرت 40% من المرضى ضعف الاستجابة 25% و متوسط في حين أظهرت 35% من المرضى استجابة جيدة.

واعتمد التقييم الهيستوباثولوجي على فحص العينات التي تم الحصول عليها من نصف الجرح الذي تم حقنه ونصف الجرح الذي لم يتم حقنه قبل وبعد علاج الندبه وقد وجد في الندبات التغلظية المخليبه ألياف الكولاجين، التي هي كبيرة بشكل غير طبيعي، كثيفة، واسعة، ورتبت بشكل عشوائي. تم العثور على عدد قليل من الخلايا الليفية والعديد من الأوعية الدموية الصغيرة التي شكلت حديثا. في المقابل وجد في الندبات التضخمية الكولاجين وهو يتحفظ بالشكل العقدي، مع سمك منتظم إلى حد ما من الألياف مع مواز لها محور طويل إلى البشرة. وشهدت الخلايا الليفية بعدد أكثر من الندبات التغلظية المخليبه

وأظهرت الندبات الواسعه مصنوعة من ألياف الكولاجين بالتوازي مع البشرة. و لا يشبه الياف الكولاجين الموجوده في الندبات التغلظيه او التضخمييه.

الدراسه باستخدام المجهر الضوئي ودراسة هيكلية فانقة من الأجزاء من الندبات التي تم حقنها باستخدام عقار خماسي الفلورويوراسيل أظهرت تحسنا ملحوظا. الفحص باستخدام صبغة (H & E) أظهرت انخفاض سمك الندبة، وانخفاض حجم حزام الكولاجين، والتفتت والتمزق من ألياف الكولاجين. وقد تقلص الأوعية الدموية بشكل ملحوظ بعد العلاج.

وأظهر فحص الأنسجة من الندبات الواسعة لا فرق ملحوظ بين النصفين الذي تم حقنه و الذي لم يتم حقنه باستخدام العقار. وقد تطابقت النتائج الهيستوباسولوجيه مع النتائج الاكلينيكيه في هذه الدراسه.

الملخص العربي

لجنة الإشراف

.....
أ.د./ رؤوف مصطفى جمعه
أستاذ جراحة التجميل والإصلاح
كلية الطب
جامعة الإسكندرية

.....
أ.د./ إيمان لبيب سالم
أستاذ جراحة التجميل والإصلاح
كلية الطب
جامعة الإسكندرية

.....
أ.د./ ليلى كمال يونس
أستاذ الباثولوجى
كلية الطب
جامعة الإسكندرية

oborika.nad.com

دراسة إكلينيكية وهيستوباثولوجية لعلاج الندبات المشوهة باستخدام الحقن الموضعي لعقار
خماسي الفلورويوراسيل بعد استئصالها جراحيا

مقدمة من

شريف إبراهيم حجازى

بكالوريوس الطب والجراحة - جامعة الإسكندرية، 2008

للحصول على درجة

الماجستير

فى

الجراحة

موافقون

.....

.....

.....

لجنة المناقشة والحكم على الرسالة

أ.د / إيمان لبيب سالم
أستاذ جراحة التجميل والإصلاح
كلية الطب
جامعة الإسكندرية

أ.د / نادر جمعه المليجي
أستاذ جراحة التجميل والإصلاح
كلية الطب
جامعة طنطا

أ.د / ناصر أحمد غزلان
أستاذ جراحة التجميل والإصلاح
كلية الطب
جامعة الإسكندرية



دراسة إكلينيكية وهستوباثولوجية لعلاج الندبات المشوهة باستخدام الحقن الموضعي لعقار خماسي الفلورويوراسيل بعد استئصالها جراحيا

رسالة علمية

مقدمة إلى كلية الطب - جامعة الإسكندرية
إستيفاء للدراسات المقررة للحصول على درجة

الماجستير

في

الجراحة

مقدمة من

شريف إبراهيم حجازي

بكالوريوس الطب والجراحة - جامعة الإسكندرية، 2008

2015